PATHOLOGIC AND TOXICOLOGIC STUDIES ON HERBICIDE (ARGOLD) IN COMMON CARP

A. F. El-Shaieb and A. S. Diab*

Department of Pathology, Faculty of Vet. Med., Mansoura University, *Department of Fish Diseases, Fish Research Center, Abbassa, Egypt.

ABSTRACT

One hundred and eighty common carp fish (70-85 gm B.wt.) were equally divided into 3 groups (gps.) to study the clinical signs , lesions and residues of herbicide Cinmethylin (argold) . Gp.(1) was kept as untreated control. Gps. (2&3) were exposed to 0.1 and 0.2 ppm Cinmethylin/liter respectively for 28 days. The clinical signs were recorded and 15 fish from each group were necropsied after 1,2,3 and 4 weeks from the beginning of experiment. Samples were taken from fish muscles to detect Cinmethylin residues . Specimens were collected from the liver , kidneys, spleen , gills, stomach , intestine and brain then fixed in 10 % neutral buffered formalin . Paraffin sections, 5u thick, were prepared and stained with hematoxylin and eosin and examined microscopically .

The clinical signs were severe in gp.(3) particularly 4 weeks after exposure and were represented by hyperexcitation and respiratory manifestations (swimming near water surface with opened mouth). The fish showed muscular spasm , loss of balance and tried to jump out from the aquarium. The lesions were similar among fish of gps. (2&3) . The severity of the lesions increased after 4 weeks of exposure (gp.3) . Macroscopically , the viscera and gills were congested . Microscopically , the hepatic cells showed vacuolar and hydropic degenerations. The portal areas showed fibroblastic proliferation infillrated with numerous mononuclear cells. The hepatocytes, around the central veins, were necrotic and replaced with extravasated blood. The hepatic capsule was thickened with hyalinized fibrous connective tissue, infiltrated with round cells. Some pancreatic acinar cells were vacuolated, necrotic and the acini contained few inflammatory cells. The kidneys showed congested glomeruli beside degenerative changes in some renal tubules. The epithelial lining of some renal tubules showed hyaline droplet degeneration and coagulative necrosis . The renal capsule was thick-ened by fibrous tissue. Numerous proliferating melanomacrophage centers were no-

J. Vet. Med. Res. (125:136)

ticed among the renal tubules. The spleen showed necrosis of the hemopoletic tissue. The gill filaments showed congestion beside telangiectasis of the secondary lamellae. Desquamation of the epithelial covering of the secondary lamellae was noticed. The stomach and intestine showed metaplasta of the epithelial lining to goblet cells. Focal necrosis of the gastric glands was noticed. Congestion and edema with the presence of eosinophilic granular cells (ECG) and lymphocytes were noticed in the gastric and intestinal lamina propria. The brain showed degenerated neurons , satellitosis, neurophagia and focal gliosis. Degenerated Purkinje cells were noticed in the cerebellum . Demyelination of some nerve fibers was encountered in fish of gp.(3) which survived till the end of the experiment .

Significant levels of Connelhylin residues were encountered throughout the period of exposure. The greater concentration was induced with prolonging the period of exposure.

It could be concluded that exposure of the common carp to boll concentrations of Cinmethylin induced a great toxicosis to fish, manifested by clinical signs and lesions with presence of its residues in the muscles which could induce serious hazards upon their consumers.

INTRODUCTION

Environmental pollution is one of the serious problems in the world. Herbicides are used to control aquatic vegetation in operation of irrigation drainage system. Cinmethylin (Argold) is a relatively new herbicide for the control of annual grass weeds and the suppression of a wide spectrum of broad leaf weeds and sedges in transplanted rice. It is considered as a selective herbicide for use in padding rice. Moreover it is widely used in rice fields as a herbicide to kill undesired weeds and grasses (Peterson et al. 1983). Schulz (1972) described interstitial hemorrhage and fatty change of tubular epithelium in kidneys of Carp exposed to herbicide Kamex at concentrations of 6 and 12 ppm. The liver showed focal necrosis , hemorrhages and cholangitis. Moreover endocarditis and myocarditis were noticed . Similar lesions were described in Common carp exposed to Rifit herbicide (El-Bouhy et al . 1992). Tilapia exposed to 22 ppm Dichlobenti showed mild lesions in the gills, liver and brain (Diab 1992). He added that the induced lesions were severe by extension of the exposure time. Lam et al. (1983) found that the liver of rats, orally given. Cinmethylin, showed centrolobular degenerative changes. On the other hand Larson (1988) didn't find any lesions in dogs, treated orally with Cinmethylin.

The aim of the present work was to study the clinical signs. lesions and muscle residues of Cinnethylin herbicide in the Common carp (Cyprinus caprino).

MATERIAL AND METHODS

One hundred and eighty Common carp (Caprinus carpino) were collected from Abbassa fish farm. The average weight and length were 70-85 gm and 15-17 cm respectively. Fish were brought alive to the laboratory and kept in a well areated glass aquaria measuring 100 x 50 x50 cm. Fish were acclimatized on dechlorinated tap water for 15 days. Each aquarium was supplied with two air pumps. The water temperature was fixed at $27^{\circ}C \pm 2$. The total hardness and dissolved oxygen content were 50.8 mg/L as (Ca CO3) and 5.6 mg/dl O2 respectively. The pH was 7-8.5. The fish were fed on commercial pelleted ration at a rate of 20% body weight, once daily. The fish were divided into 3 equal groups. Gp [1] was kept as untreated control. Gps. (2&3) were respectively exposed to 0.1 and 0.2 ppm Cinnetbylin /liter for 28 days.

The clinical signs were recorded, and 15 fish from each group were necropsied after 1.2.3 and 4 weeks from the beginning of the experiment (Plump and Bowser 1983). Samples were taked from the 0sh muscles to detect Cinnethylin residues according to Lee et al. (1990) after modification of Ramsteiner et al. (1974).

Spectmens were collected from the liver , kidneys , spleen , gills, stomach, intestine and brain and fixed in 10% neutral buffered formalin. Paraffin sections of 5 u thick were prepared and stained with bematoxylin and eosin and examined microscopically (Luna 1968).

RESULTS AND DISCUSSION

Clinical signs :

The clinical signs varied according to the concentration and period of exposure. The clinical signs were sever among fish of gp. (3) particularly after 4 weeks of exposure and were represented by hyperexcitability and respiratory manifestations (Swimming near to the water surface with opened month). The fish showed muscular spasm and loss of balance beside trying to jump out from the aquarium. 4 weeks after exposure.

Macroscopically, the common lesions in all the necropsied fish of gps.(2&3), were the accumulation of fluid in the abdominal cavity with congested viscera and gills. Microscopically, fish of gps.(2&3) exhibited nearly similar microscopic lesions, in the examined organs. The severity of the lesions increased in fish exposed to the high concentration (gp.3). The hepatic cells showed vacuolar and hydropic degenerations. The portal areas showed fibroblastic proliferation infiltrat-

J. Vet. Med. Res.

ed with numerous mononuclear cells particularly around the bile ducts. The latter showed retained bile inside its lumina (Fig. 1). The hepatocytes showed necrotic changes and were replaced with extravasated blood, particularly around the central veins, 2-3 weeks exposure. The hepatic capsule was thickened with hyalinized fibrous tissue and round cell infiltration. Some pancreatic acinar cells appeared vacuolated and necrotic. The acinar luminal contained few inflammatory cells (Fig. 2). The hepatic sinusolds and central veins were highly congested Numerous ble ducts with periductal fibrosis (Fig. 3) were encountered mainly in fish which survived for long periods (3-4 weeks). The kidneys revealed overdistension of the peritubular blood vessels with immature explored and focal hemorrhages in all necropsied fish (Fig. 4). The hemopoietic elements showed variable degrees of activation. Congestion of the glomeruli beside degenerative changes of some renal tubules could be noticed in fish exposed for 2 weeks (Fig. 5). The epithelial lining of some renal tubules showed hyaline droplet degeneration, particularly in Rsh necropsied after 1 & 2 weeks exposure (Fig. 6). Moreover, coagulative necrosis of some renal tubules, represented by dissociated renal epithelium with cosinophilic homogenous cytoplasm and pyknotic nuclei, was noticed in fish necropsied after 3 &4 weeks exposure. Hyaline casts were noticed inside the lumina of some renal tubules. The renal capsule appeared thick by 0brous tissue with numerous proliferating melanomacrophage centers (Fig. 7) which were distributed among the renal tubules. The spleen showed necrotic lymphoid tissue which was replaced by edema and eosinophilic debris, particularly in fish exposed for 4 weeks (Figs. 8 & 9). Hyperplasta of the melanomacrophage centers was encountered. Depletion of the hemopoietic elements was noticed in fish which survived to the end of the experiment. The gills showed severe congestion of the gill Naments in all the necropsted fish of gps. (2 & 3) (Figs. 10 & 11). Telangiectasis of the secondary lamellae was seen after 2 weeks exposure. Desquamation of the epithelial covering of the secondary lamellae or complete sloughing of the secondary lamellae could be seen in some cases, 3 & 4 weeks exposure. Mild focal proliferation of the epithelial covering of the free portion of the secondary lamellae with fusion could be seen in some cases (Fig. 12). Vacuolation of the epithelial cell covering of the gill rackers with aggregations of numerous eosinophilic granular cells (EGC) were common in fish of gps. (2 & 3) (Fig. 13). The gill arch revealed congestion beside hemorrhage and edema. The stomach showed metaplasia of the epithelial lining to goblet cells in the majority of fish in gps. (2 &3) at different periods. Focal necrosis of the glandular epithelium of the gastric glands, represented by pyknosis, was noticed 2 & 3 weeks after exposure. Edema and congestion with the presence of EGC and some lymphocytes could be seen in the lamina propria after 2, 3 and 4 weeks exposure (Fig. 14). The smooth muscles showed focal hyaling degeneration and edenia 4 week after exposure. The Intestine showed goblet-cell metaplasia of the epithelial covering of the villi with the presence of basophilic mucus adherent to the intestinal epithelium in fish exposed for 3 weeks (Fig. 15). The lamina propria

J. Vet. Med. Res.

A. F. El-Shaieb and A. S. Diab

and submucosa showed congestion, edema and infiltration with lymphocytes and EGC after 4 weeks exposure. Moreover, the smooth muscles showed hyaline degeneration. The brain showed degenerated neurons, satellitosis, neuronophagia and focal gliosis in diencephalon of fish of gp. (3) necropsied after 3 & 4 weeks exposure. Congestion, edema and few round cells were focally observed in the meninx primitiva (covering of the brain). Degenerated Purkinje cells were noticed in the cerebellum. Demyelination of some nerve fibers was encountered mainly in fish of gp.(3) which survived till the end of the experiment (Fig.16).

Rsidues of Cinmethylin :

Table (1) shows the residues of Cinmethylin in the inuscles of Common carp (gps. 2 &3) exposed to 0.1 and 0.2 ppm respectively compared with (gp.1). untreated control. The residues were dose and time dependent.

The present study declared serious effects of Cinnetbylin in the Common carp. The used doses did not induce mortalities but induced clinical signs represented by hyperexcitation of fish. swimming near the water surface with respiratory and nervous troubles, particularly in fish of gp. (3). Such clinical signs could be attributed to the gills and brain lesions. The absence of deathes in our work may be due to the low concentration of the used herbicide. These findings are in agreement with **EI-Bouhy et al. (1992)** who mentioned that the concentration of Rifit herbicide showed no observable acute toxicity on fingerlings of common carp.

The postmortem findings indicated toxicosis, represented by accumulation of fluids in the body cavities and congestion of the viscera and gills. These lesions explained the action of herbicide on the vascular endothelium and liver tissue (Johns et al. 1997). Boller et al. (1973) showed ascites in fish intoxicated with dichlobenil. The histopathologic changes in the liver were mainly the picture of toxic hepatitis beside destruction of hepatopancreatic tissue and periductular fibrosis. Similar results were reported by Diab (1992) who exposed tilapia fish to 0.22 ppm dichlobenil for one month. He described degenerative changes in the hepatocytes. The difference in the intensity of lesions could be due to the difference of the used herbicide and type of fish. The renal lesions declared nephropathy represented by hyaline and hydropic degenerations and necrotic changes of the tubular epithelium accompanied with hemorrhages and activation of hemopoletic elements. The forementioned results are partially in concurrence with El.Bouhy et al (1992) who described activation of the hemopoletic elements with severe renal congestion. In the Common carp, exposed to Rift herbicides. The gill lesions were severe and indicated the scalous effect of the used herbicide on the respiratory organs. These lesions were

J. Vet. Med. Res.

A. F. El-Shaleb and A. S. Diab

congestion, telangiectases, hemorrhages and edema accompanied by sloughing of the secondary lamellae (gp. 3) and desquamation with hyperplasial of lamellar epithelium on the tips of gill filaments (gp. 2). These results could be due to the direct contact between tissue of gills and the used herbleide. Similar gill lesions were reported by Diab (1992). Wiersma Roem et al. (1978) noticed hyperpalsia and hypertrophy of gill epithelium in fish intoxicated with dichlobeall. The splenic lesions, in our work, were necrosts of the lymphold tissue, depleted hemopoletic centers and hyperplastic inclanomacrophages. These lesions could be due to toxemia induced by the prolonged exposure to the used herbicide. Similar results were reported by El-Bouhy et al. (1992). Both the gastric and intestinal lesions. in our investigation, were related to the local action of the herbicide on the mucosae. The brain lestons, in our results, included degenerated neurons, focal gliosis, edema, congestion and demyelination of some nerve axons and indicated that the used herbicides induced neural Injury. These results are partially in accordance with Diab (1992) who found brain edema induced by the used 2 levels of exposure to dichlobenil (0.22 and 2.2 ppm) in Oreochromis niloticus. Significant levels of Cinmethylin residues were encountered throughout the period of exposure. The greater concentration was induced with prolonging the period of exposure. Our results are consistent with Lee et al. (1990) who found significant amount of Cinmethylin residues in muscles of blue gill sun fish .

It could be concluded that the exposure of common carp to both concentrations of Cinmethylin induced toxicosis in the fish manifested by clinical signs and lesions with the presence of its residues in the muscles which could induce serious bazards upon their consumers.

A. F. El-Shaieb and A. S. Dlab

		Residues of Cinmethylin (ppm) in muscles			
of Cinmethylin	7 day	14 days	21 days	28 days	
Contiol	0.0	0.0	0.0	00	
0.1 ppm	49 12	51 72	60.11	60.44	
0.2 µpm	99 84	118.16	136.61	261 97	
•	0.1 ppm	Control 0.0 0.1 ppm 49 12	Control 0.0 0.0 0.1 ppm 49 12 51 72	Control 0.0 0.0 0.0 0.1 ppm 49 12 51 72 60.11	

Table 1: Groups, Concentrations and residues	ol Cinmethylin (ppm) in muscles at different periods of exposure.
--	---

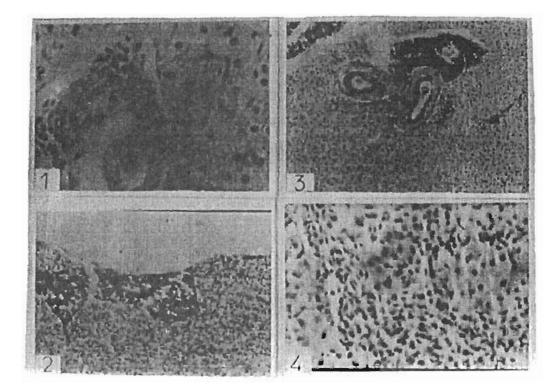

- Fig. (1). Liver, (gp.2) one week exposure, showing mononuclear cell infiltration, libroblastic proliferation and retained bile in the lumens of bile ducts. H&E, X 600.
- Fig. (2). Liver, (gp.2) 3 week exposure, showing vacualated and neurolic pancreatic aciní. H & E., X 150
- Fig. (3). Liver, (gp 3) 4 week exposure, showing librosis around the bile ducts. H & E., X 150.
- Fig. (4). Kidnay, (gp 2) one weak exposure, showing local hemorrhage among the renal tubules . H & E., X 600

J. Vet. Med. Res.



- Fig.(5). Kidney, (gp 2) 2 weeks exposure, showing hypercellularity of the glomeruli basida degenerative changes in the renal tubules. H&E., X 500.
- Fig. (6). Kidney, (gp.3) 2 week exposure, showing hyaline droplel and hydropic degenerations in the tubular epithelium beside glomerular congestion. H&E. X600.
- Fig. (7). Kidney, (gp.2) 4 work exposure , showing thickened renal capsule with presence of numerous melanomacrophage centers , H&E., X 150.
- Fig. (B). Spleen, (gp3) 3 week exposure, showing local necrosis, H&E., X 150.

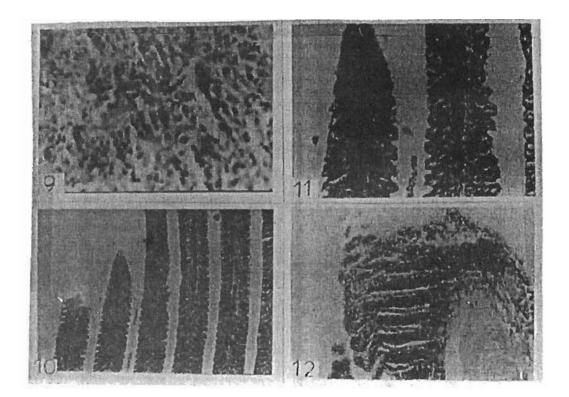

- Fig. (9). A high power of lig .(8) to show the necrotic derbis and edema replacing the lymphoid tissue. H & E., X 600
- Flg. (10). Gills, (gp.2) 2 week exposure, showing congested gill filaments . H&E., X 150.
- Fig. (11). A high power of fig (10) to show the severe congestion of the gill filaments . H&E , X 600.
- Fig. (12). Gills, (gp.3) 4 week exposure, showing hyperplastic epethelial covering and fusion of the secondary lamellar epithelium. H&E., X 150.

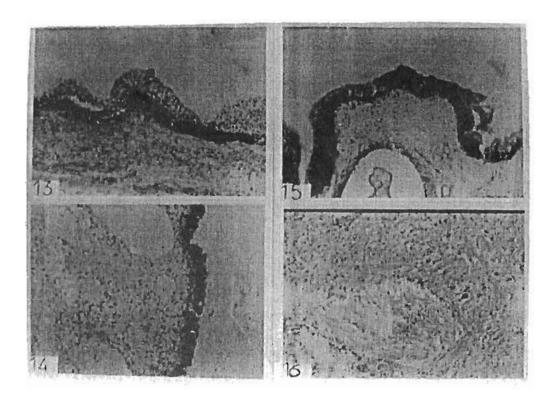

- Flg. (13). Gills. (gp. 3) 4 week exposure, showing vacuolated epithelial covering of the gill rackers. H & E., X 150
- F(g. (14). Stomach, (gp.3) 2 week exposure, showing edenia, EGC and lymphocyles in the lamina propria , H&F ., X 150.
- Fig. (15). Intestine, (gp 2) 3 week exposure, showing mucus covering the intestinal apithellum. H&E., X 150.
- Fig.(16). Brain, (gp.3) 4 week exposure, showing demyelination of some nerve libers . H&E , X 150.

REFERENCES

- Boller, G.; Maa H. L and Bootsm, R. (1973): The toxicity of the herbicide dichlobenil to gold fish. Inst. Vel. Pharma. and Toxicology. Uni. Utrecht. Netherlands .38(3) 733-740.
- Diab. A. S. (1992) : Biochemical toxicological studies on the herbicide dichlobenil on (Oreochroints niloticus) fish. Ph.D. Thesis, Toxicology Dept., Fac. of Vet Med., Zagazig Univ.
- El-Bouhy, Z.; Ghonlem, M.: Saleh, G.; El-Kelsh, M. and Essa, M. (1992) : Studies on the effect of RIBt 500 EC.berbicide on Common carp (Caprinus carpino), Benha Vet .Med J. 3 (1) 192-202.
- Jones, T. C.; Hunt, R. D. and King, N. W. (1997) : Veterinary Pathology, 6th ed., Lee and Febiger. Philadelphia.
- Lam, A. S.; Parker, C. M.; Wimberley, H. C.; Wilborn, W. L. and Gardiner, T. H. (1983) : Subchronic feeding study of SD 95481/ in the rat (Vol 102). Houston, Shell Development Co., WRC. RiR-321.
- Larson D. M. (1988) : Cinch herbicide (technical) reversibility of toxicity in Beagle dogs (A12 inorth feeding study with 6 months reversibility). Mt. Vernon, Indjana, TPS, Study No. 210 E- 505 646- 86.
- Lee, P. W., Forbis, A. D. and Larry, F. (1990) : Bloaccumulation of Cinmethylin in blue gill sunfish. J. Agric. Food . Chem. 38, 323-327.
- Luna, J. L. (1968) : Manual Histological Stating Method of the Armed Forces Institute of Pathology. 3rd ed. ME Graw-Hill. Comp. New York, USA.
- Peteson, L.W.; Woodward, M. D.; Foster, J.P.; Lee, P. W. and Gross, J. R. (1983) : Shell Development Co., Technical information.
- Plump, G. A. and Bowser, P. R. (1983) : Microbial ("ish Disease", Laboratory Manual Alabama Agriculture Experimental Station, Auburn University.
- Ramsteiner, K.; Hormann, W. K. and Eberle, O. D. (1974) : Multiresidue methods of triazine herbicides. Journal of the AoAc Vol. 57, No.(1).
- Schulz, D. P. (1972): Proliferative endocarditis in the heart of carp after exposure to berbicide. Karmex. Zentrabatt für Veterinar Medizin.
- Wiersma Roem, W. J.: Vischer, L. W.; Frederix Wolter, S. E. and Wild, O. D. (1978) · Subacute toxicity of herbicide dichlobenil in rainbow trout. Proceeding 5th EWRs. Inter-Symposium on Aquatic Weed. Amesterdam 261-268.

J. Vet. Med. Res.

Vol. П. No. 1, 2000

A. F. El-Shaieb and A. S. Diab

قت هذه الدراسة على ١٨٠ من أسماك المبروك تراوح وزنها حوالى ٢٠ – ٨٥ جم قسمت إلى ثلاث مجموعات متساوية لدراسة الأعراض الإكلينيكية والتغيرات الرضبة ونسب بقايا المبيد فى الأنسجة الناتجة من التعرض لمبيد الحشائش الأرجولد. المجموعة الأولى وتركت كضابط للتجربة. المجموعة الثانية والثالثة تعرضت إلى ٢٠ – ٢٢. جز، فى المليون من الأرجولد. المجموعة الأولى وتركت كضابط للتجربة. المجموعة الثانية والثالثة تعرضت إلى ٢٠ – ٢٢. جز، فى المليون من المبيد لكل لتر ما، على الترتيب لمدة ٢٨ يوم. كانت الأعراض ممثلة فى أعراض تنفسية والطفو بالقرب من السطح مع فتح الفم وانقباض العضلات وفقد التوازن وكانت التغيرات المرضبة ممثلة فى أعراض تنفسية والطفو بالقرب من السطح مع فتح الفم وانقباض العضلات وفقد التوازن وكانت التغيرات المرضبة ممثلة فى إحتفان الأحشاء الداخلية والخياشيم أما التغيرات المرابع من السطح مع فتح تح المور ما لعضلات وفقد التوازن وكانت التغيرات المرضبة ممثلة فى إحتفان الأحشاء الداخلية والخياشيم أما التغيرات ألما مع منائلة وانقباض العضلات وفقد التوازن وكانت التغيرات المرضبة ممثلة فى إحتفان الأحشاء الداخلية والخياشيم أما التغيرات ألمن المعر والمرب كان المرسبة عملة فى إحتفان الأحشاء الداخلية والحياشيم أما التغيرات ألما بي من العمر ولكانت معائلة فى كل من المجموعة ٢ ٦ ولولكنها كانت شديدة فى المجموعة الثالثة خصوصاً بعد ٤ أسابيع من التعرض للمبيد ركان أهمها فى الكبد هو إمتلاء مناطق الحيز البابى بالنسيج الليفى والعديد من الخلايا اللبمفاوية وتنكرز فى خلايا الكبد مول الأوعبية الدموية والتى حل محلها نزيف دموى بالإضافة إلى تنكرز راضح فى اللبيمفاوية وتنكرز مى النبيبات الكلوية مع زيادة فى مراكز الميلانوماكروفاج وكان هناك البنكرياس وأوضحت الكلية إحتقان شديد وتنكرز فى النبيبات الكلوية مع زيادة فى مراكز الميلانوماكروفاج وكان هناك موت البنكرياس وأوضحة الموافانية المولية بالاضية المعنية إلى موت البعض الخلايا اللبمانوية فى الطحال أما الخياشيم فكان بها إحتقان واتساع فى الأوعبة الموافي المولية الرفاني كرونا موت لموت بعض الخلايا اللمناني في الأربي الموضية الحلول أما الخياشيم فكان بها إحتقان واتساع فى مراكز الميلانوماكروفاج وكان هناك ووتوع الخلايا المطنة اللمانية إلى مائل المعابية ومون مانه خلايا المون الموافية والأمعاء إلى خلابا ووتوع الخلايا اللمطنان واحتقان فى ا

Vol. JI, No. 1, 2000

J. Vet. Med. Res.